The characteristic “alveolus nest sign” in solid pseudopapillary neoplasm of the pancreas

OPEN
ACCESS



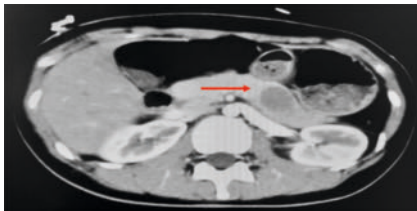

► **Fig. 1** Contrast-enhanced computed tomography scan revealed a round, well-defined, hypodense lesion (red arrow) within the pancreatic body.



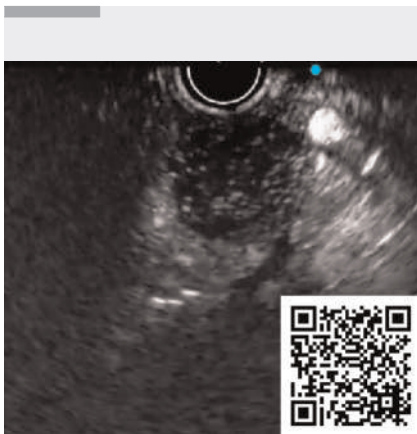

► **Video 1** The alveolus nest sign during the arterial and venous phases of contrast-enhanced harmonic endoscopic ultrasound.



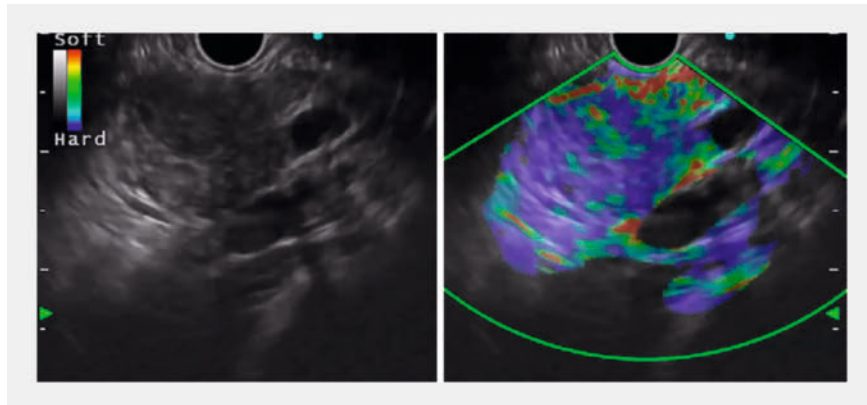

► **Fig. 2** Endoscopic ultrasound elastography revealed a 2×2.5-cm hypoechoic mass that was predominantly hard (blue) with dispersed heterogeneous soft (green) areas.



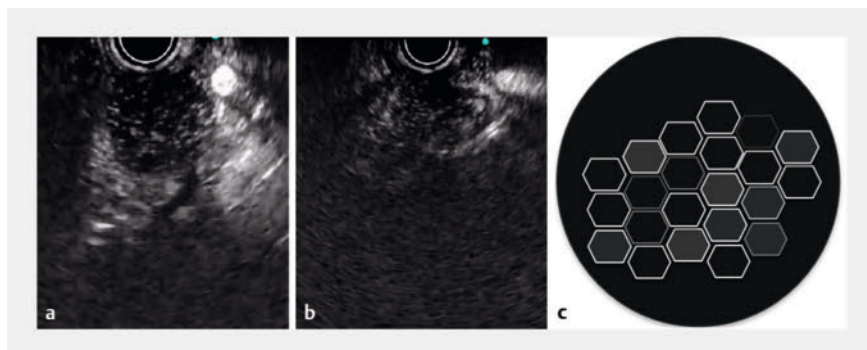

► **Fig. 3** Contrast-enhanced harmonic endoscopic ultrasound revealed hyperechoic solid granular components interspersed with small anechoic regions within the pancreatic mass. **a** Arterial phase. **b** Venous phase. **c** Visual representation of the alveolus nest sign.

A 23-year-old woman presented with a 1-week history of abdominal pain radiating to the back. The pain was not relieved by proton pump inhibitors. Contrast-enhanced abdominal computed tomography scan demonstrated a round, well-defined, hypodense lesion within the pancreatic body (► **Fig. 1**). On endoscopic ultrasound (EUS) elastography there was a 2×2.5-cm hypoechoic mass that was predominantly hard (blue) with dispersed heterogeneous soft (green)

areas (► **Fig. 2**). Contrast-enhanced harmonic endoscopic ultrasound (CH-EUS) revealed hyperechoic solid granular components interspersed with small anechoic regions within the pancreatic mass (► **Fig. 3**). These characteristics were typical of the “alveolus nest sign” and were present during the arterial and venous phases of CH-EUS (► **Video 1**). EUS-guided fine-needle biopsy with subsequent histopathologic examination (► **Fig. 4**) and immunohistochemical

analysis (► **Fig. 5**) yielded a definitive diagnosis of solid pseudopapillary neoplasm (SPN). The patient underwent distal pancreatectomy for definitive treatment.

SPN is an uncommon pancreatic neoplasm exhibiting low malignant potential. It predominantly affects young females and is characterized by indolent behavior, with an excellent long-term prognosis for the majority of patients [1–4]. CH-EUS examination may reveal char-



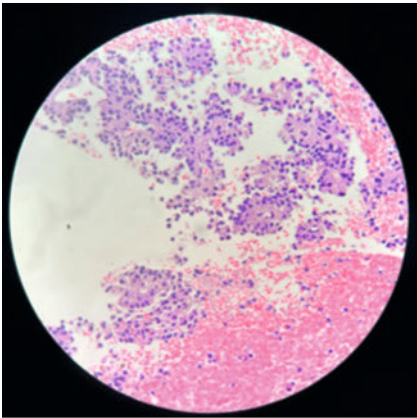

► **Fig. 4** Histopathology specimen showed scattered epithelioid cells with clear or eosinophilic cytoplasm arranged in sheets or papillary shapes.

acteristic features suggestive of SPN pathology, including the presence of an intralesional pseudopapillary architecture or intratumoral clefting, also termed the “alveolus nest sign” [1,2]. On CH-EUS, the alveolus nest sign is seen as a region with isoechogenicity to hyperechogenicity, containing a solid and granular component. This component is interspersed with multiple small anechoic areas of varying sizes. These anechoic regions become evident on CH-EUS typically 40 seconds after contrast injection. The presence of this sign at any time within 40 seconds to 5 minutes post-contrast administration is considered characteristic of the alveolus nest sign [1,2]. CH-EUS is useful in differentiating SPN of the pancreas from other pancreatic tumors. Alveolus nest sign is a characteristic feature of SPN on CH-EUS.

Endoscopy_UCTN_Code_CCL_1AF_2AZ



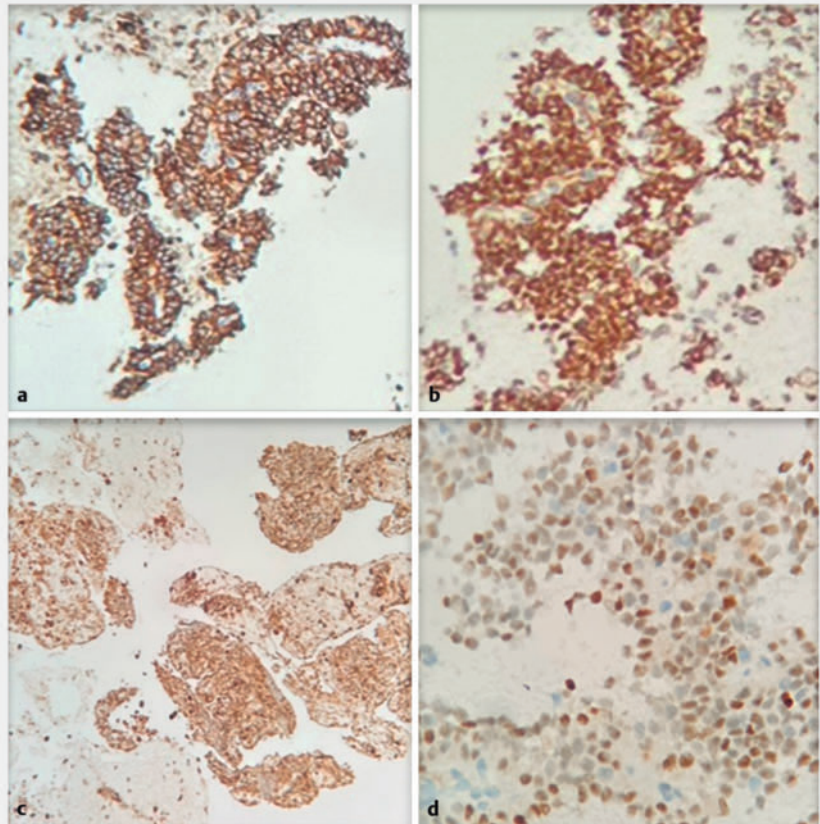

► **Fig. 5** Immunohistochemical tests showed the following positive results. **a** CD56. **b** β -catenin. **c** α -1-antitrypsin. **d** Progesterone receptor.

Funding Information

The Natural Science Foundation of Zhejiang Province
LQ23H160047
Zhejiang Medical and Health Science and Technology Plan
WKJ-ZJ-2136, 2022RC056, 2023ZR120, 2023RC229
Zhejiang Province’s 2023 Key R&D Plan Project
2023C03054
Hangzhou Medical and Health Science and Technology Plan
A20230021

Conflict of Interest

The authors declare that they have no conflict of interest.

The authors

Weigang Gu¹, **Justin Ryan L. Tan**^{2,1}, **Hang Bin Jin**¹, **Quifeng Lou**¹, **Ka Shing Cheung**^{3,4,1}, **Jianfeng Yang**¹, **Xiaofeng Zhang**¹

- 1 Department of Gastroenterology, Hangzhou First People’s Hospital, Hangzhou, China
- 2 Section of Gastroenterology, Chinese General Hospital and Medical Center, Manila, Philippines
- 3 Department of Medicine, The University of Hong Kong-Shenzhen Hospital, Shenzhen, China
- 4 Queen Mary Hospital, Hong Kong, Hong Kong

[‡] These authors contributed equally.

Corresponding author

Xiaofeng Zhang, MD

Department of Gastroenterology, Hangzhou First People's Hospital, 261 Huansha Road, Shangcheng District, Hangzhou 310006, Zhejiang, China
zxf837@tom.com

References

- [1] Ishikawa T, Itoh A, Kawashima H et al. A case of solid-pseudopapillary neoplasm, focusing on contrast-enhanced endoscopic ultrasonography. *J Med Ultrason* (2001) 2011; 38: 209–216. doi:10.1007/s10396-011-0313-z
- [2] Kataoka K, Ishikawa T, Ohno E et al. Differentiation between solid pseudopapillary neoplasm of the pancreas and nonfunctional pancreatic neuroendocrine neoplasm using endoscopic ultrasound. *Pancreas* 2022; 51: 106–111

- [3] Papavramidis T, Papavramidis S. Solid pseudopapillary tumors of the pancreas: review of 718 patients reported in English literature. *J Am Coll Surg* 2005; 200: 965–972. doi:10.1016/j.jamcollsurg.2005.02.011
- [4] Kim MJ, Choi DW, Choi SH et al. Surgical treatment of solid pseudopapillary neoplasms of the pancreas and risk factors for malignancy. *Br J Surg* 2014; 101: 1266–1271. doi:10.1002/bjs.9577

Bibliography

Endoscopy 2024; 56: E662–E664

DOI 10.1055/a-2353-6114

ISSN 0013-726X

© 2024. The Author(s).

This is an open access article published by Thieme under the terms of the Creative Commons Attribution License, permitting unrestricted use, distribution, and reproduction so long as the original work is properly cited.

(<https://creativecommons.org/licenses/by/4.0/>)

Georg Thieme Verlag KG, Rüdigerstraße 14, 70469 Stuttgart, Germany



ENDOSCOPY E-VIDEOS

<https://eref.thieme.de/e-videos>



E-Videos is an open access online section of the journal *Endoscopy*, reporting on interesting cases

and new techniques in gastroenterological endoscopy. All papers include a high-quality video and are published with a Creative Commons CC-BY license. *Endoscopy E-Videos* qualify for HINARI discounts and waivers and eligibility is automatically checked during the submission process. We grant 100% waivers to articles whose corresponding authors are based in Group A countries and 50% waivers to those who are based in Group B countries as classified by Research4Life (see: <https://www.research4life.org/access/eligibility/>).

This section has its own submission website at

<https://mc.manuscriptcentral.com/e-videos>