# C A S E Isolated left ventricular non-compaction: an unusual indication for heart transplantation

Katherine YY Fan 范瑜茵 Carmen WS Chan 陳穎思 LC Cheng 鄭力翔 Ryan LY Ko 高立仁 YM Lam 林銳明 MH Jim 詹民康 Timmy WK Au 區永谷 Cally KL Ho 何嘉麗 Elaine P Wang 王裴憶蘭 Elaine MC Chau 周慕慈 WH Chow 周榮興

We report a patient with isolated left ventricular non-compaction diagnosed by echocardiography and cardiac magnetic resonance imaging. She developed refractory congestive heart failure and subsequently underwent successful heart transplantation. This type of cardiomyopathy is thought to be caused by the arrest of normal embryogenesis of the endocardium and myocardium. The spectrum of clinical, radiological, and pathological abnormalities is discussed.

#### Case report

In 2003, a 43-year-old woman was referred to our cardiology clinic with a diagnosis of hypertrophic cardiomyopathy after family screening using transthoracic echocardiography (TTE). Her 14-year-old son had been diagnosed with hypertrophic cardiomyopathy 2 years beforehand. The family history revealed that the patient's mother suffered sudden cardiac death at the age of 56 years. A repeat TTE, however, showed the presence of numerous prominent trabeculations and deep sinusoids, especially in the apical and posterior wall. The left ventricle's systolic function was impaired with an ejection fraction estimated at 32%. Cardiac catheterization showed normal coronary arteries. The cardiac output (CO) and cardiac index (CI), measured using thermodilution, were 3.2 L/min and 2.25 L/min/m<sup>2</sup> respectively. She had no other cardiac abnormalities. Cardiac magnetic resonance (CMR) imaging confirmed extensive areas of prominent trabeculation and inter-trabecular recesses of the left ventricle with relative sparing of the basal septum. The delayed contrast images revealed diffuse patchy endocardial, epicardial and mid-wall myocardial enhancement at the non-compacted left ventricular walls, suggestive of extensive myocardial fibrosis (Fig 1). These areas matched the irreversibly hypoperfused sites detected by the myocardial perfusion imaging. Hence, a diagnosis of isolated left ventricular non-compaction cardiomyopathy (LVNC) was made. A CMR imaging subsequently performed on her son also showed features diagnostic of LVNC rather than hypertrophic cardiomyopathy.

Key words Cardiomyopathies; Heart failure; Heart transplantation; Heart ventricles; Ventricular dysfunction, left

Hong Kong Med J 2009;15:378-80

Grantham Hospital, Aberdeen, Hong Kong: **Cardiac Medical Unit** KYY Fan, FRCP, FHKAM (Medicine) RLY Ko, MRCP, FHKAM (Medicine) YM Lam, FHKAM (Medicine) MH Jim, FRCP FHKAM (Medicine) WH Chow, FRCP, FHKAM (Medicine) **Department of Pathology** EP Wang, FHKCPath, FHKAM (Pathology) Queen Mary Hospital, Pokfulam, Hong Kong: **Department of Medicine** CWS Chan, FRCP, FHKAM (Medicine) **Cardiothoracic Surgical Department** LC Cheng, FRCS, FHKAM (Surgery) TWK Au, FRCS, FHKAM (Surgery) CKL Ho, FRCS, FHKAM (Surgery) Hong Kong Sanatorium and Hospital, Happy Valley, Hong Kong EMC Chau, FRCP, FHKAM (Medicine)

Correspondence to: Dr KYY Fan E-mail: yyfan@hkucc.hku.hk As the patient remained asymptomatic with New York Heart Association class I, she declined further intervention until July 2008 when she presented with rapid deterioration of exercise tolerance and shortness of breath on minimal exertion. An echocardiogram showed markedly impaired left ventricular systolic and diastolic function with an ejection fraction of 11%. She had hypotension (blood pressure 75/50 mm Hg) so intravenous inotropic agents were administered. Cardiac catheterization was performed and her CO was markedly reduced (1.03 L/min only, her CI=0.75 L/min/m<sup>2</sup>). In view of her persistently low CO despite intravenous inotropic agents, an intra-aortic balloon counterpulsation pump (IABP) was inserted for haemodynamic support. She was put on the high-priority heart transplantation waiting list and underwent successful heart transplantation after 4 weeks of IABP support. Pathological examination of the explanted heart found anatomical features of LVNC (Fig 2). Her postoperative course was uneventful and she remained well 3 months after the cardiac transplantation, on a standard immunosuppressive regimen.

### Discussion

Left ventricular non-compaction cardiomyopathy has recently been classified as a primary cardiomyopathy.<sup>1</sup> It is characterised by a two-layer structure of thickened myocardial wall presenting with a thin, compacted epicardial layer, and an excessively thickened non-compacted endocardial layer. The non-compacted endocardial layer consists of prominent myocardial trabeculations and deep intertrabecular recesses that lie in continuity with the left ventricular cavity.<sup>2</sup> Failure of the normal compaction process of the ventricular endomyocardium is thought to reflect an arrest of cardiac embryogenesis. Left ventricular non-compaction cardiomyopathy is associated with a broad spectrum of clinical and pathophysiological findings with an unclear natural history.<sup>3</sup> Apart from causing

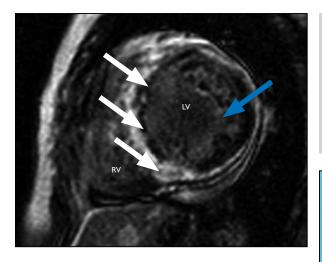

FIG 1. Delayed contrast enhancement image acquired using a 1.5-T magnetic resonance imaging machine at the same location as Figure 2

The trabeculations and deep recesses (blue arrow) are well illustrated. There was diffuse epicardial enhancement suggesting fibrosis at the septum and inferior wall of LV (white arrows) [LV denotes left ventricle, and RV right ventricle]

diastolic and/or systolic left or global ventricular dysfunction with decreased CO and subsequent left ventricular hypertrophy, the prominent aberrant ventricular trabeculae may predispose to abnormal cardiac conduction and potentially fatal ventricular arrhythmias, together with an increased incidence of thrombo-embolism.4-6 Several studies have recently reported asymptomatic familial disease in some patients and there may be a milder phenotype with a more favourable prognosis than that previously described.<sup>3,7</sup> Improvements in echocardiographic and CMR imaging have also facilitated detection of previously unrecognised asymptomatic cases. Patients with symptoms of heart failure, a history of sustained ventricular tachycardia or an enlarged left atrium have a worse prognosis.<sup>3</sup> Because of the familial association with LVNC, it is recommended that first-degree relatives undergo screening echocardiography.

pathophysiological mechanisms The of the different clinical manifestations in isolated ventricular non-compaction are poorly understood. Heart failure is thought to be secondary to diastolic ventricular dysfunction. Myocardial ischaemia may be the predominant mechanism underlying progressive systolic dysfunction. While the intertrabecular recesses receive blood directly from the left ventricular cavity, the epicardial and endocardial layers of the myocardium, including the trabeculations themselves, rely on the coronary circulation for their blood supply. Epicardial coronary artery anatomy is characteristically normal in LVNC, but magnetic resonance imaging and thallium-201 scintigraphy show subendocardial and transmural

## 孤立性左心室心肌致密化不全: 心臟移植的一個罕見指標

本文報告一宗用超聲及磁共振心臟成像診斷的孤立性左心室心肌致密 化不全的病例。病人出現難治性充血性心力衰竭,她繼而成功接受心 臟移植手術。這種心肌症被認為是心內膜及心肌層於早期胚胎發育受 阻引致。本文並討論有關此病的臨床、放射學,以及病理學的異常。

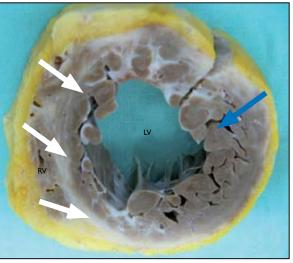

FIG 2. Explanted heart showing left ventricular non-compaction with prominent trabeculations and deep recesses (blue arrow) in the left ventricle

There is diffused fibrosis at the interventricular septum and inferior wall (white arrows) [LV denotes left ventricle, and RV right ventricle]

perfusion defects, often corresponding to zones of non-compacted myocardium.<sup>8,9</sup> Both interstitial fibrosis and 'scarring' in the form of focal replacement fibrosis occur, the latter consistent with microscopic ischaemic infarcts in the sub-endocardium.<sup>10</sup>

Clinical studies suggest that LVNC is often familial with a predominantly autosomal dominant inheritance with incomplete penetrance.<sup>11</sup> It has also been linked to mutations in several genes including *ZASP*,  $\alpha$ -dystrobrevin and *G4.5* (encoding tafazzin which is associated with Barth syndrome<sup>11-13</sup>) but these are infrequent causes of the disease. The genetic basis of the disease remains unresolved in most patients with LVNC.

Although LVNC is usually diagnosed using echocardiography and, increasingly, by magnetic resonance imaging, there is no current universally accepted definition of LVNC. Some criteria require a double-layered appearance of the myocardium on twodimensional echocardiography (maximal end systolic ratio of non-compacted layer to compacted layers of >2 is diagnostic)<sup>2</sup> and CMR imaging<sup>14</sup> while others require only prominent or numerous left ventricular trabeculations.<sup>15</sup> Cardiac magnetic resonance imaging is unique among non-invasive imaging modalities in that it can identify sub-endocardial scarring and fibrosis, highlight the prominent trabeculations, and provide accurate functional data, making it a critical diagnostic tool. When extensive myocardial fibrosis is seen along with the distinctive features of LVNC on CMR imaging, heart transplantation should be considered early.

We believe symptomatic patients with isolated ventricular non-compaction should be considered for transplant early, as we found this anomaly only minimally responsive to conventional medical therapy. Although the progressive clinical course may be slow, when patients do develop heart failure symptoms they can deteriorate very rapidly, requiring active intervention.

#### References

- 1. Maron BJ, Towbin JA, Thiene G, et al. Contemporary definitions and classification of the cardiomyopathies: an American Heart Association Scientific Statement from the Council on Clinical Cardiology, Heart Failure and Transplantation Committee: Quality of Care and Outcomes Research and Functional Genomics and Translational Biology Interdisciplinary Working Groups; and Council on Epidemiology and Prevention. Circulation 2006;113:1807-16.
- 2. Jenni R, Oechslin E, Schneider J, Attenhofer Jost C, Kaufmann PA. Echocardiographic and pathoanatomical characteristics of isolated left ventricular non-compaction: a step towards classification as a distinct cardiomyopathy. Heart 2001;86:666-71.
- 3. Lofiego C, Biagini E, Pasquale F, et al. Wide spectrum of presentation and variable outcomes of isolated left ventricular non-compaction. Heart 2007;93:65-71.
- Oechslin EN, Attenhofer Jost CH, Rojas JR, Kaufmann PA, Jenni R. Long-term follow-up of 34 adults with isolated left ventricular noncompaction: a distinct cardiomyopathy with poor prognosis. J Am Coll Cardiol 2000;36:493-500.
- 5. Chin TK, Perloff JK, Williams RG, Jue K, Mohrmann R. Isolated noncompaction of left ventricular myocardium. A study of eight cases. Circulation 1990;82:507-13.
- 6. Ichida F, Hamamichi Y, Miyawaki T, et al. Clinical features of isolated noncompaction of the ventricular myocardium: long-term clinical course, hemodynamic properties, and genetic background. J Am Coll Cardiol 1999;34:233-40.
- 7. Murphy RT, Thaman R, Blanes JG, et al. Natural history and familial characteristics of isolated left ventricular non-

compaction. Eur Heart J 2005;26:187-92.

- Soler R, Rodriguez E, Monserrat L, Alvarez N. MRI of subendocardial perfusion deficits in isolated left ventricular noncompaction. J Comput Assist Tomogr 2002;26:373-5.
- Jenni R, Wyss CA, Oechslin EN, Kaufmann PA. Isolated ventricular noncompaction is associated with coronary microcirculatory dysfunction. J Am Coll Cardiol 2002;39:450-4.
- Burke A, Mont E, Kutys R, Virmani R. Left ventricular noncompaction: a pathological study of 14 cases. Hum Pathol 2005;36:403-11.
- 11. Sasse-Klaassen S, Gerull B, Oechslin E, Jenni R, Thierfelder L. Isolated noncompaction of the left ventricular myocardium in the adult is an autosomal dominant disorder in the majority of patients. Am J Med Genet A 2003;119:162-7.
- 12. Vatta M, Mohapatra B, Jimenez S, et al. Mutations in Cypher/ZASP in patients with dilated cardiomyopathy and left ventricular non-compaction. J Am Coll Cardiol 2003;42:2014-27.
- 13. Bleyl SB, Mumford BR, Thompson V, et al. Neonatal, lethal noncompaction of the left ventricular myocardium is allelic with Barth syndrome. Am J Hum Genet 1997;61:868-72.
- Petersen SE, Selvanayagam JB, Wiesmann F, et al. Left ventricular non-compaction: insights from cardiovascular magnetic resonance imaging. J Am Coll Cardiol 2005;46:101-5.
- 15. Stöllberger C, Finsterer J, Blazek G. Left ventricular hypertrabeculation/noncompaction and association with additional cardiac abnormalities and neuromuscular disorders. Am J Cardiol 2002;90:899-902.